

# EFSUMB Course Book, 2nd Edition

**Editor: Christoph F. Dietrich**

## **Ultrasound of the thyroid**

**Nira Beck-Razi<sup>1</sup>, Diana Gaitini<sup>1</sup>, Rhodri M Evans<sup>2</sup> Gordana Ivanac<sup>3</sup>, Christoph F Dietrich<sup>4</sup>**

<sup>1</sup>Department of Medical Imaging, Rambam Health Care Campus and Faculty of Medicine, Technion, Haifa, Israel. <sup>2</sup>Department of Diagnostics, Abertawe Bro Morgannwg University Health Board, Wales, England. <sup>3</sup>Department of Diagnostic and Interventional Radiology, Dubrava University Hospital and Medical School, University of Zagreb, Zagreb, Croatia. <sup>4</sup>Department Allgemeine Innere Medizin, Kliniken Beau Site, Salem und Permanence, Hirslanden, Berne, Switzerland

**Corresponding author:**

Nira Beck-Razi

Department of Medical Imaging, Rambam Health Care Campus and Faculty of Medicine, Technion, Haifa, Israel

Email: [n\\_beck\\_razi@rambam.health.gov.il](mailto:n_beck_razi@rambam.health.gov.il)

**Acknowledgement:** The authors thank Professor Dr. Anthony Rudd for review. The authors thank Rhodri M Evans who contributed to the first edition of the EFSUMB Course Book

## **Introduction**

High-resolution ultrasound is the most sensitive imaging test available for the examination of the thyroid gland. It is used to detect thyroid lesions, accurately calculate their dimensions, identify the internal structure and vascularisation and evaluate diffuse changes in the thyroid parenchyma. Thyroid ultrasound is able to confirm the presence of a thyroid nodule when physical examination is equivocal. It can differentiate between thyroid nodules and cervical masses from another origin, such as cystic hygroma, thyroglossal duct cyst and lymphadenopathy. Thyroid ultrasound is able to detect thyroid nodules in unusual clinical scenarios such as patients with a history of head and neck radiation, multiple endocrine neoplasia (MEN) Type II, and to diagnose lymphadenopathy in jugular, submandibular and supraclavicular chains.

## **Clinical indications**

Indications for thyroid ultrasound follow the American Association of Clinical Endocrinologists recommendations and many other guidelines and recommendations and are summarised in the following list [(1)].

## **Role of thyroid ultrasound**

There are three main roles of thyroid ultrasound:

1. To detect thyroid and cervical masses, including relapse in the thyroid bed and cervical adenopathy after thyroidectomy.
2. To differentiate between possible benign and probably malignant masses based on their sonographic appearance.
3. To guide the performance of fine-needle aspiration (FNA) biopsy and percutaneous treatment.
4. Use as a screening test in the general population for thyroid cancer

Thyroid ultrasound can provide the answers to several clinical questions:

1. Is the palpable mass within or adjacent to the thyroid?
2. Is the tumour confined to the thyroid or does it locally invade nearby structures?
3. Are cervical lymph nodes involved?
4. Is there a primary focus in the thyroid gland of a patient with cervical adenopathy?
5. Is there a post-operative residual or recurrent tumour in the thyroid bed or metastases to neck lymph nodes?

### Technical guidelines

The patient should be examined supine with the neck hyperextended (a pillow may be placed below the shoulders to achieve this). A high-frequency linear transducer (7–15MHz) [Figure 1] is used to provide enough penetration (approximately 5cm depth) and excellent resolution (0.7–1mm). This level of resolution is not achieved by any other imaging method. Images are performed on greyscale and colour Doppler.

**Figure 1** High-resolution linear transducer (7–15MHz) for of thyroid sonography.



The recommended protocol for thyroid ultrasound is in the American College of Radiology Practice Guideline [(2)], which is as follows:

1. Transverse scans of the whole gland at the upper, mid and lower poles and the isthmus, and side-by-side images of each lobe, to compare echogenicity and size of both lobes. Each lobe width and anteroposterior diameters are measured [Figure 2a].
2. Longitudinal scans through each lobe on medial, mid and lateral planes. The length of the lobes is measured [Figure 2b].
3. Identify focal lesions, measure the main lesions and identify the dominant one (according to size).
4. Document the presence of enlarged lymph nodes or thrombosed jugular vein.

Standardised ultrasound reporting criteria should be followed indicating the position, shape, size, margins, content, echogenicity and vascular pattern of the whole gland and, when present, the focal lesions. Nodules with malignant potential should be identified and FNA biopsy should be suggested to the referring physician.

**Figure 2 Thyroid measurement on (a) transverse and (b) longitudinal scans.**

a



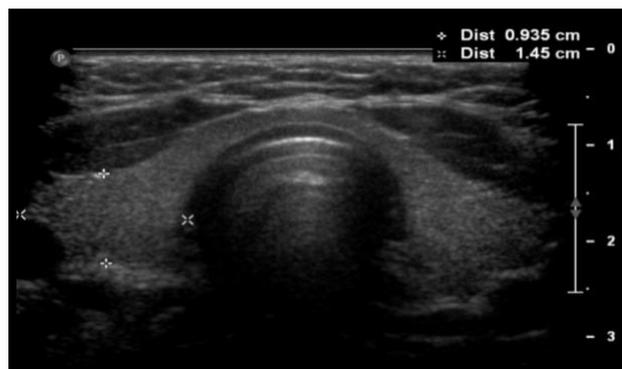

b



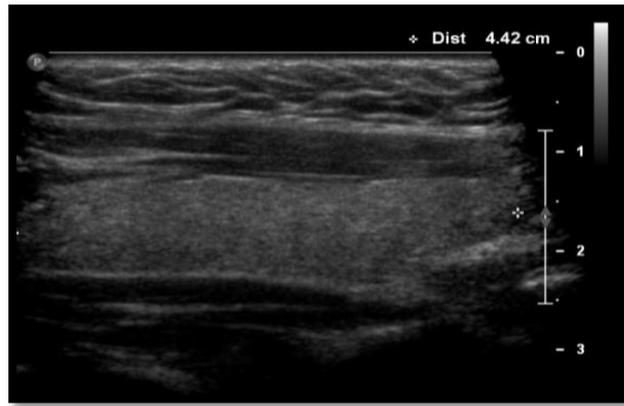

## Normal anatomy

The normal thyroid is comprised of two lobes and the isthmus, which bridges the lobes in front of the trachea. Size and shape are variable depending on the age of the patient (Table 1). It has a medium to high-level echogenicity. The relationships with the surrounding structures are as follows: ahead, the strap muscles and sternocleidomastoid muscle; behind, the trachea and longus colli muscles bilaterally, the common carotid artery and jugular vein and finally, the oesophagus lies behind the left thyroid lobe [Figure 3].

**Table 1 Normal thyroid dimensions. A-P, anteroposterior; SD, standard deviation**

Age	Longitudinal	A-P	Volume	Isthmus
Newborn	18-20 mm	8-9 mm		
1 year old	25 mm	12-15 mm		
Adult	40-60 mm	13-18 mm (up to 20 mm)	18.6 mL or gram (SD:4.5) M: 19.6 (4.7) F: 17.5 (4.2)	4-6 mm A-P

**Figure 3** Normal thyroid and surrounding structures on transverse scans. RL, right lobe; LL, left lobe; I, isthmus; E, esophagus; T, trachea; SM, strap muscles; SCM, sternocleidomastoid muscle; JV, jugular vein; CCA, common carotid artery.

a



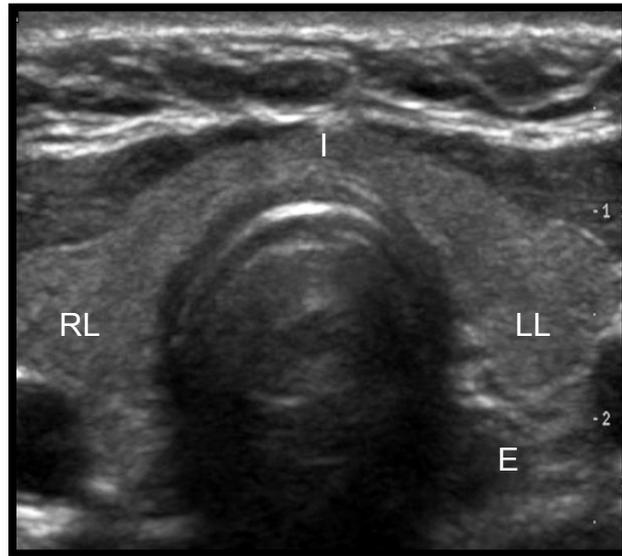

b

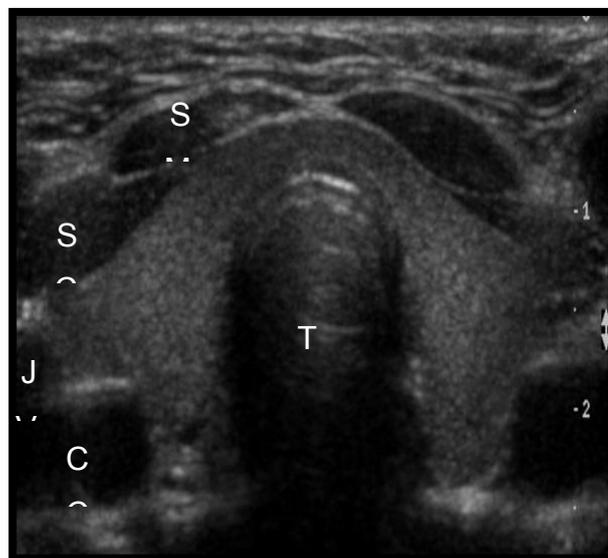

Colour and power Doppler ultrasound are useful in the evaluation of vascularity of the thyroid gland and focal masses. The thyroid gland is a richly vascularised organ. The arterial supply is provided on each side by the superior thyroid artery (a branch of the external carotid artery) and the inferior thyroid artery (a branch of the thyrocervical trunk, which is a

branch of the subclavian artery). The thyroid arteries may be localised on colour or power Doppler. Low-resistance flow is demonstrated on spectral Doppler in these visceral arteries. A peak systolic velocity in the intra-thyroid arteries is in the range of 15–30cm/s and is the highest velocity found in any superficial organ [Figure 4].

**Figure 4 Arterial vascularisation of the thyroid gland. On colour Doppler imaging the inferior thyroid artery is seen (a). On spectral display a low-resistance flow with a high systolic velocity is obtained (b).**

a



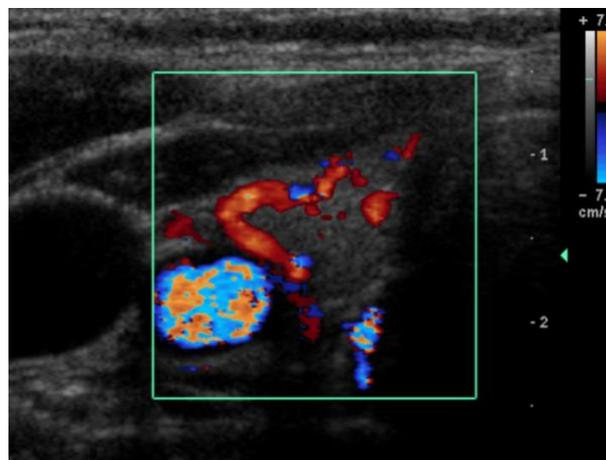

b



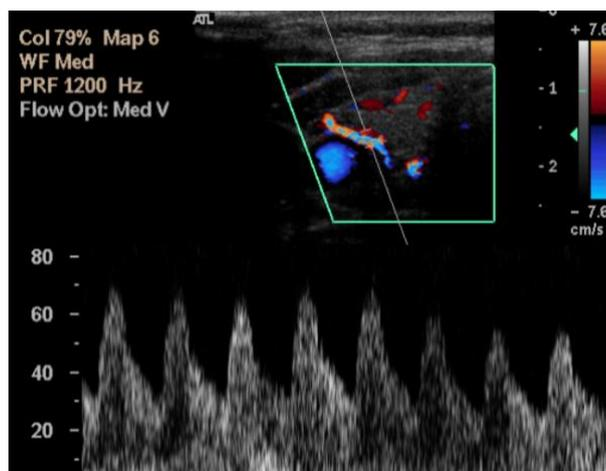

## Congenital anomalies

Congenital agenesis or hypoplasia of the thyroid gland may include the whole gland or just one of the lobes. The aortic sac of the heart descends and pulls the thyroid caudally from its origin at the base of the tongue [Figure 5], its pharyngeal connection elongates as a stalk (the thyroglossal duct), which normally disappears in the fifth to sixth week of intrauterine life. Ectopic thyroid, a deficit in migration of the thyroid gland to the lower neck, commonly develops at a sublingual or a suprahyoid position. Ectopic thyroid can be easily detected on radionuclide scans [Figure 6].

**Figure 5** Congenital developmental defects and clinical outcomes. Development of the thyroid gland begins in the first and second weeks of intrauterine life and is complete by week 11. The thyroid gland arises as an endodermal thickening at the junction of the developing anterior and posterior tongue, at the level of the foramen caecum, between the first and second branchial arches (from [] Mewly J et al, *Radiographics* 2005;25:931-948, with permission).



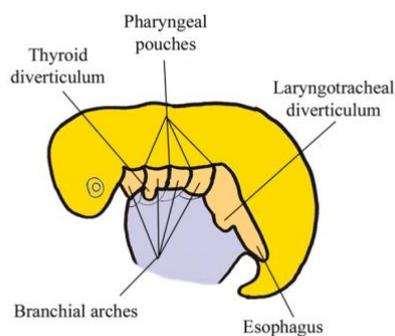

**Figure 6 Ectopic (sublingual) thyroid seen on thyroid scintigraphy ( $I^{123}$ ).**



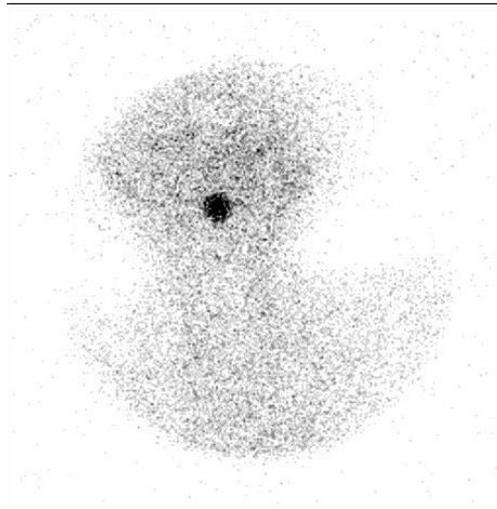

A thyroglossal cyst, forming from a persistent thyroglossal duct, appears as a neck lump in the midline [Figure 7]. A normally positioned thyroid gland must be examined to exclude thyroid agenesis. In the absence of a normal thyroid the cyst will be the only thyroid tissue present.

**Figure 7 Midline neck lump in a 2 year old male. Normal thyroid gland at the base of the neck is present (a). A cyst (cursors) is seen ahead of the isthmus of the gland. The cyst (arrow) is demonstrated between the thyroid isthmus and the hyoid bone (b). The submandibular salivary gland (SG) is shown above the cyst. A thyroid radionuclear scan was performed pre-operatively to confirm that the thyroid gland was present and functioning normally.**

a



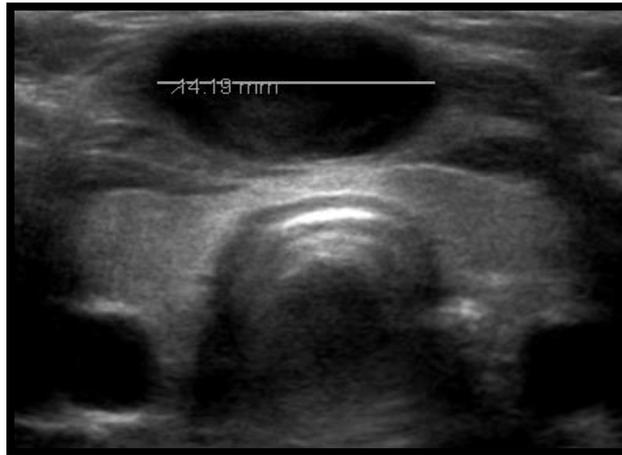

b

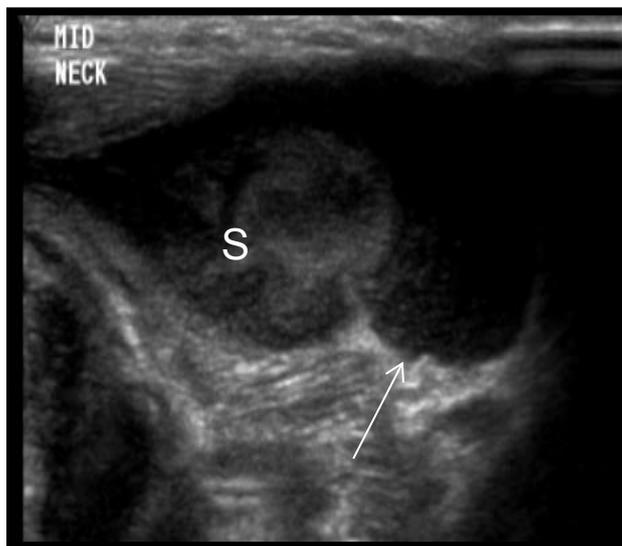

## Benign thyroid nodules

### Nodularity

The development of nodules can be regarded as a normal part of the maturation process of the thyroid. The incidence correlates directly with age [Figure 8].

**Figure 8** Incidence of thyroid nodules (y) at ultrasound (US)/autopsy and on palpation related to patient age (3).

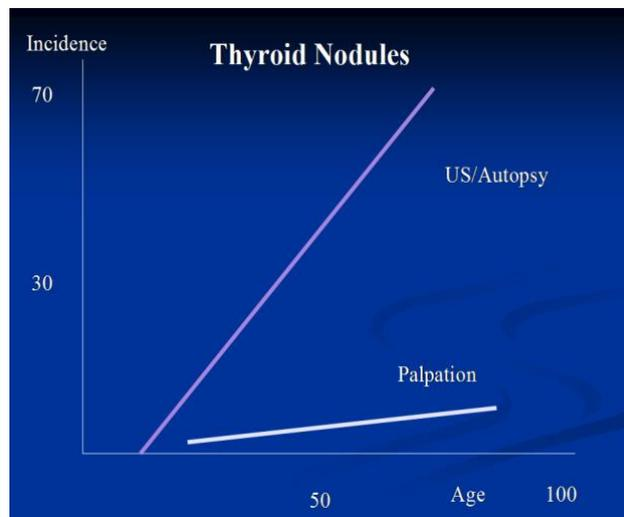

Ultrasound is an extremely sensitive tool for the detection of nodules and is equal to that of pathologists at post-mortem. There is a 30–70% incidence of thyroid nodules on ultrasound examination, depending on the age of the patient population. However, while the incidence of nodularity within the thyroid is high, the incidence of thyroid cancer is low. In the United Kingdom, the quoted incidence of thyroid carcinoma is 1 per 50000 patients per annum. Therefore, a radiologist or thyroid surgeon working in a large hospital with a catchment population of 500,000 patients would expect to see only 10 new cases of thyroid cancer a year. However, a radiologist could reasonably expect to see thyroid nodules in approximately half of the patients scanned each year. The dilemma for the radiologist or sonographer is how to identify the few thyroid cancers present within a multitude of benign thyroid nodules.

Fortunately, there are some well-documented signs that can be used in the differentiation of benign from malignant thyroid nodules on ultrasound. Thyroid nodules are formed as a result of hyperplasia and involution within the thyroid. These hyperplastic nodules frequently undergo a process of cystic degeneration *i.e.* they contain cystic areas as they mature. As the nodules evolve, haemorrhage may occur within the nodule that can increase the cystic component [Figure 9].

**Figure 9 Thyroid nodularity. Normal thyroid with an uncommon absence of nodules (a). Iso- and hyperechoic benign thyroid nodule with a halo present and cystic degeneration (b).**

a



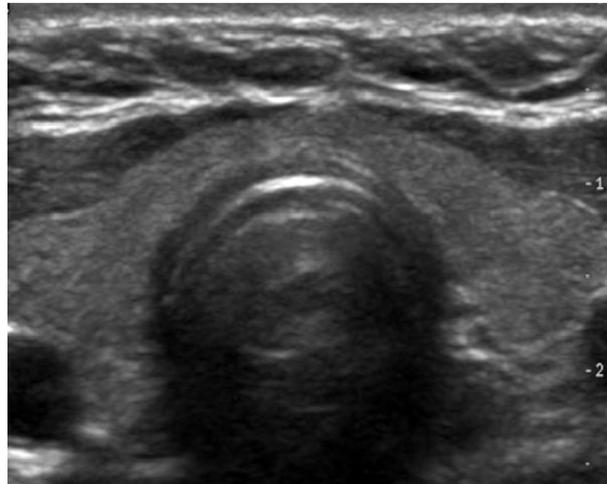

b



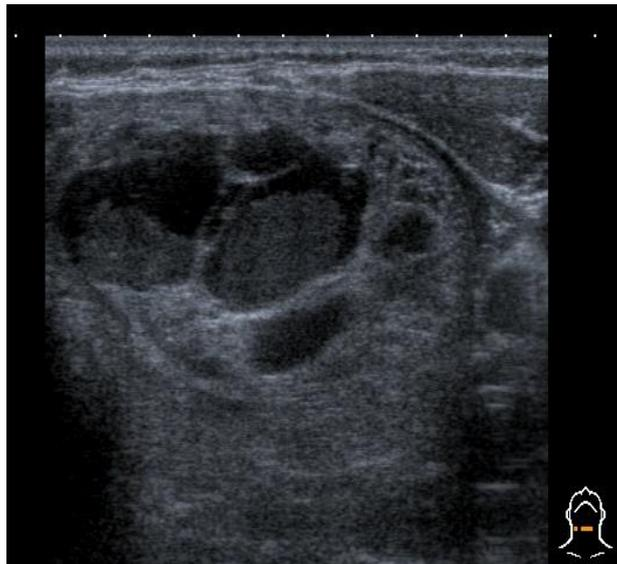

**PREVIEW CHAPTER ONLY FOR THE REMAINING 72 PAGES PLEASE PURCHASE THE FULL CHAPTER.** You can purchase the full chapter for just 2.99 GBP by clicking on the link below and completing your purchase on the Secure PayPal server.

  **PayPal** Check out

The safer, easier way to pay